

**Disease is typified by oral vesicles  
that rupture producing ulcers.**



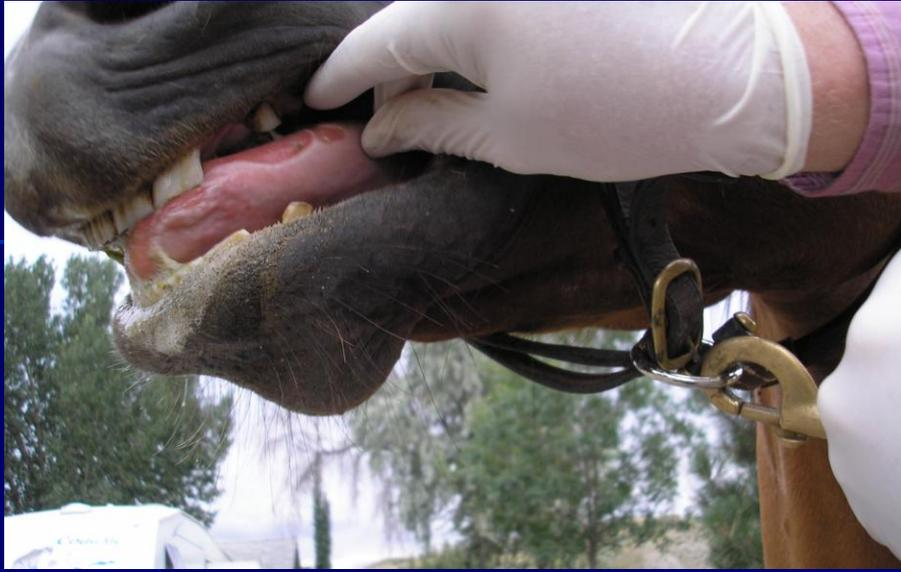

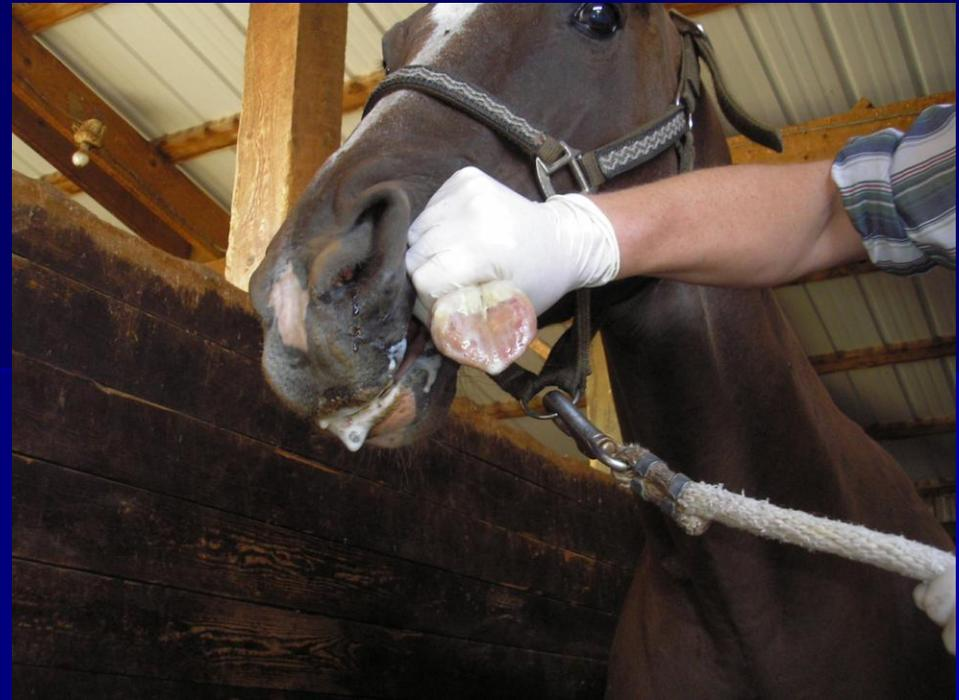

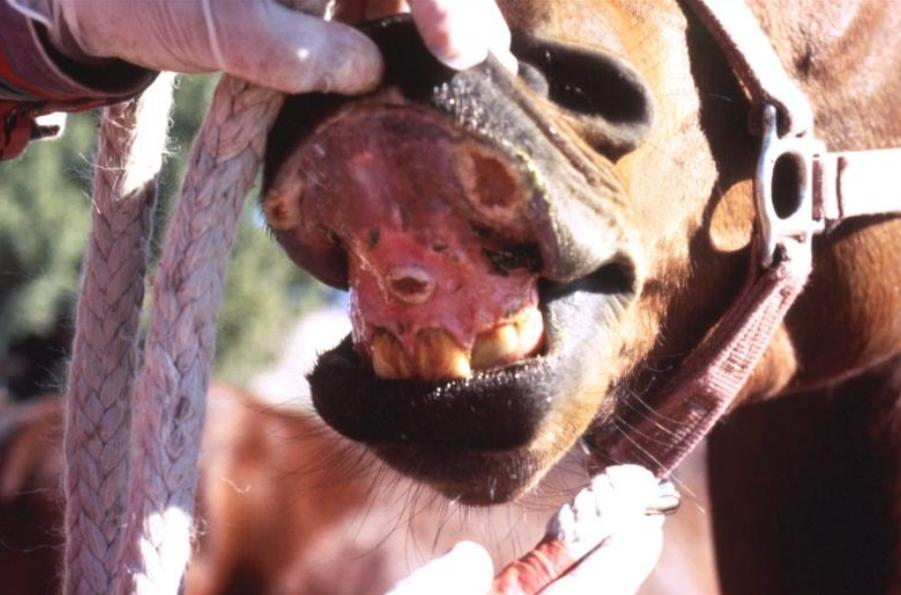

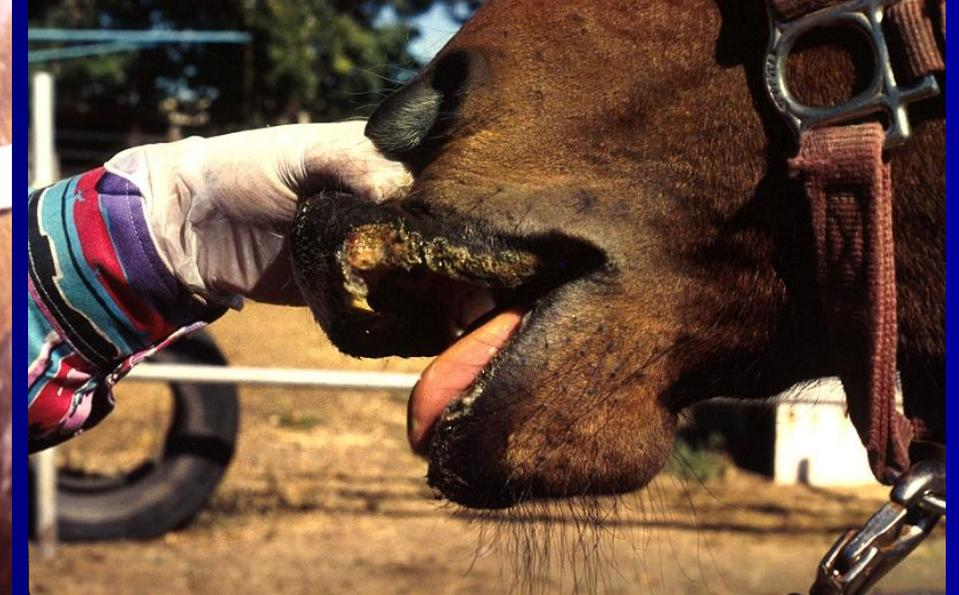

Photos by Drs. Brent Thompson and Fred Bourgeois